

Appendix 1: (A) Lips of a 60-year-old woman showing widespread diffuse pigmentation on the inner aspects. (B) Pigmentation on the hard palate.

A



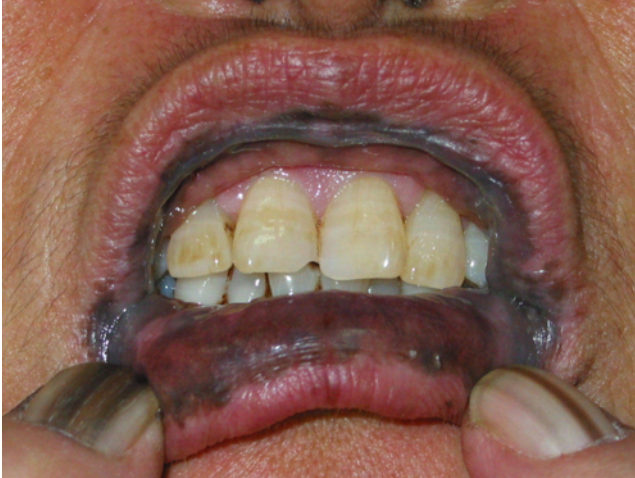

B

