

**Appendix 1 (as supplied by the authors): Three-point scale used to determine degree of visibility of the urethral meatus in uncircumcised boys.** Reproduced with permission from Marques TC, Sampaio FJ, Favorito LA. *Int Braz J Urol* 2005;31:370-4.

**Non-Visible**



**Partially Visible**



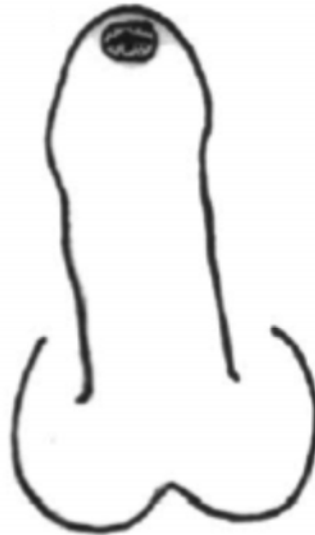

**Completely Visible**

