Appendix 1: Orbital CT scan (A) showing enophthalmos and an ill-defined mass in the antero-superior orbit (arrow) infiltrating the eyelids and orbital septum on the left side. A biopsy showed nests of infiltrating tumor cells at low (10x magnification; left) and high power (40x magnification; right); immunohistochemistry confirmed the cells to be HER2 negative and estrogen-receptor positive metastatic breast carcinoma.

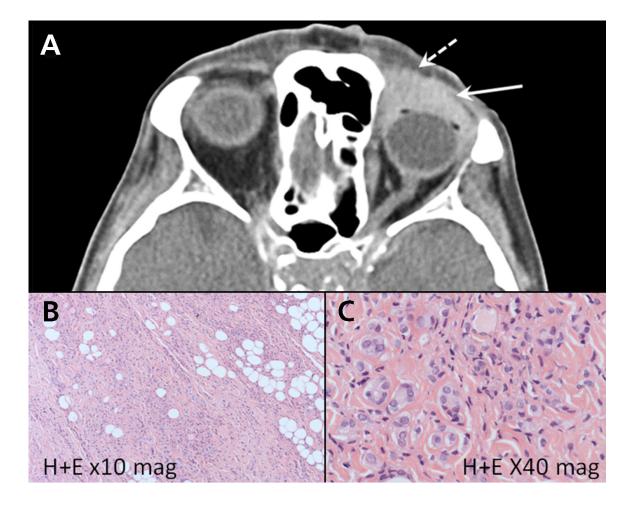

Appendix to: Novitskaya E, Rene C. Enophthalmos as a sign of metastatic breast carcinoma. *CMAJ* 2013. DOI:10.1503/cmaj.120726. Copyright © 2013 The Author(s) or their employer(s). To receive this resource in an accessible format, please contact us at cmajgroup@cmaj.ca.