

Appendix 1 (as supplied by the authors): Chest radiograph



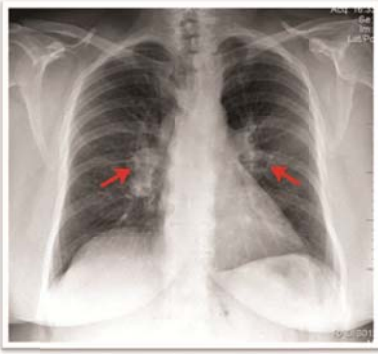

Radiograph of the patient's chest showing bilateral adenopathy of the hilar lymph nodes without interstitial markings.