

**Figure S1:** A chest radiograph taken during the patient's first hospitalization, showing a right-sided pneumonia and large pleural effusion



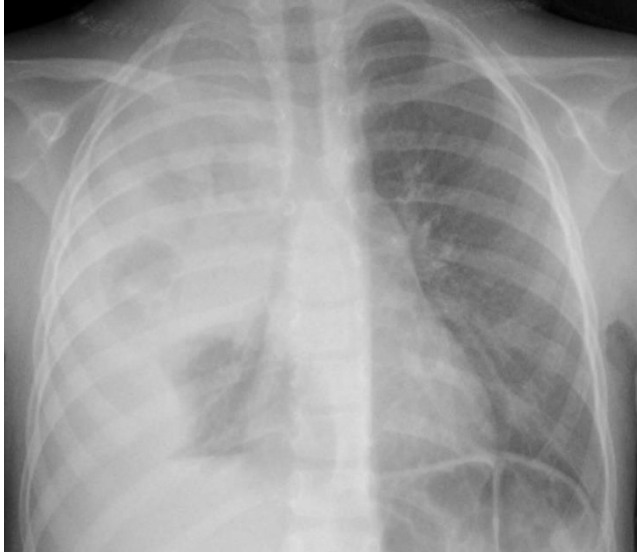

**Figure S2:** A chest radiograph done 8 months after presentation, showing complete resolution of the hydropneumothorax without procedural intervention

